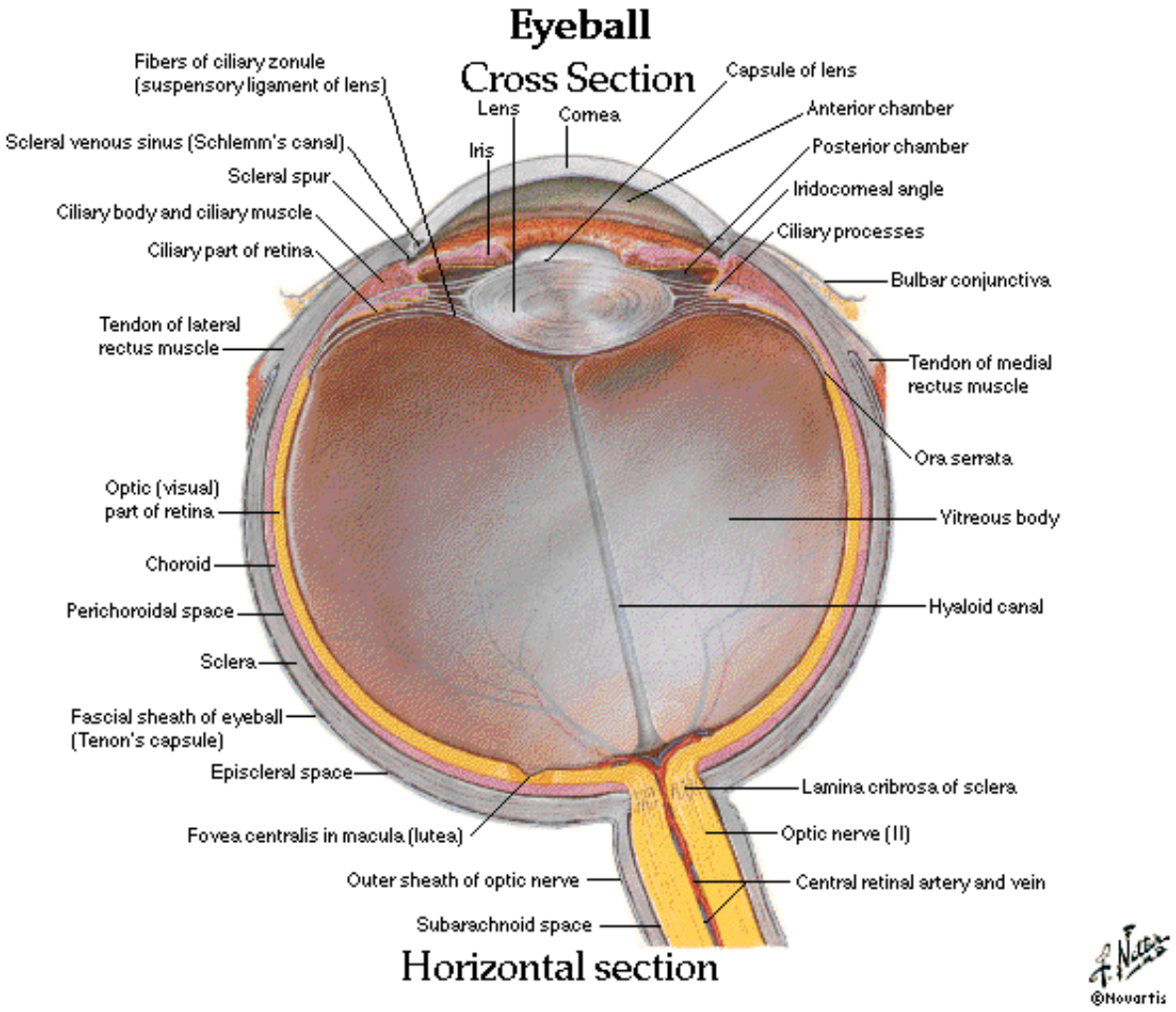
Eyeball
Cross Section
Fibers of ciliary zonule (suspensory ligament of lens)
Lens
Cornea
Capsule of lens
Anterior chamber
Scleral venous sinus (Schlemm's canal)
Iris
Posterior chamber
Scleral spur
Iridocorneal angle
Ciliary body and ciliary muscle
Ciliary processes
Ciliary part of retina
Bulbar conjunctiva
Tendon of lateral rectus muscle
Tendon of medial rectus muscle
Ora serrata
Optic (visual) part of retina
Vitreous body
Choroid
Perichoroidal space
Hyaloid canal
Sclera
Fascial sheath of eyeball (Tenon's capsule)
Episcleral space
Lamina cribrosa of sclera
Fovea centralis in macula (lutea)
Optic nerve (II)
Outer sheath of optic nerve
Central retinal artery and vein
Subarachnoid space
Horizontal section
©Novartis